MD AFROZ

24/08/2022 12:29:55

35 Years Male

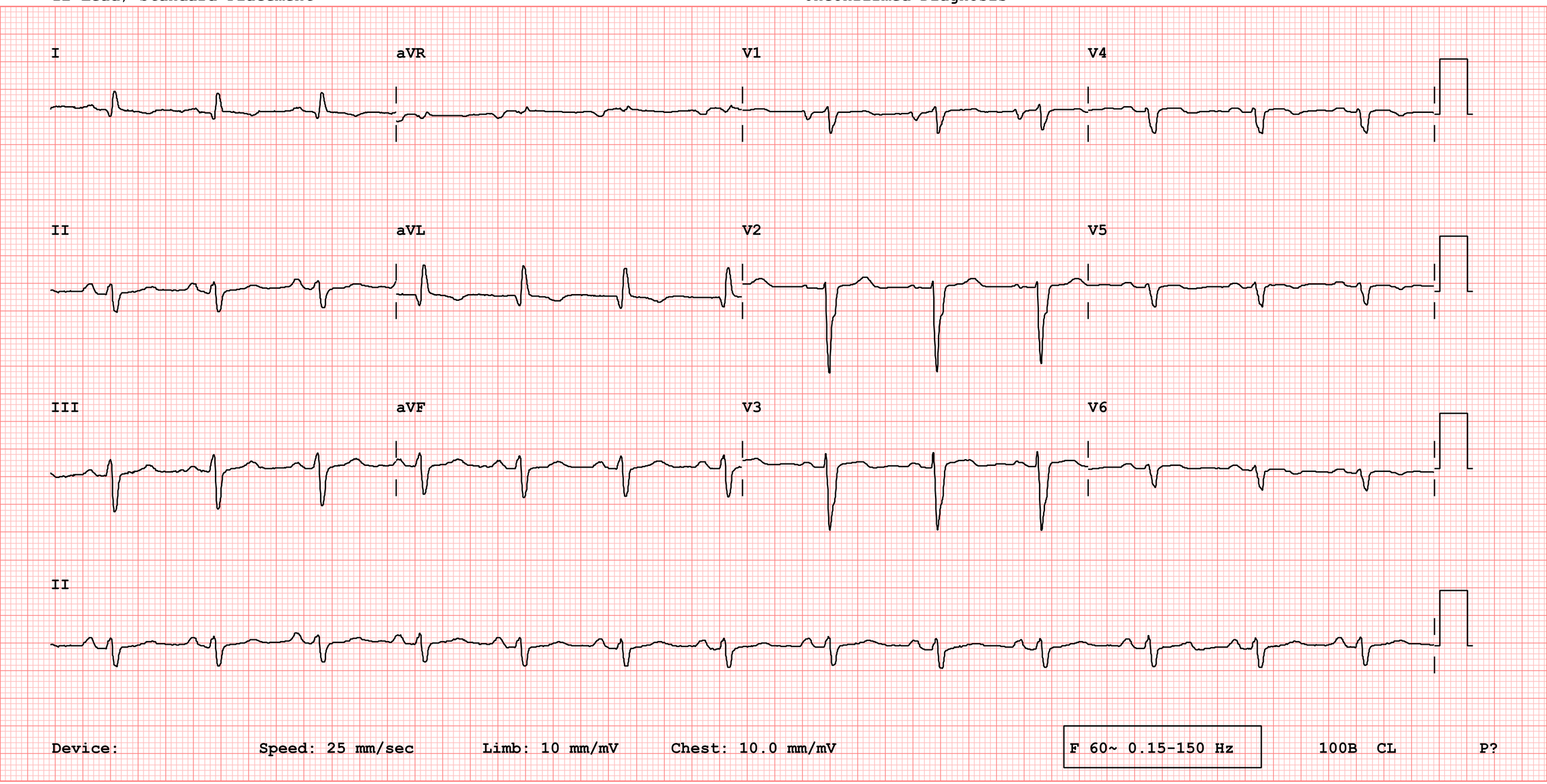
SRINIVASA HEART CENTRE,HNK,WGL.

Rate	80	. SINUS RHYTHM	normal P axis, V-rate 50- 99
RR	750	. PROBABLE LEFT ATRIAL ENLARGEMENT	P >50mS, <-0.10mV V1
PR	179	. LEFT ANTERIOR FASCICULAR BLOCK	axis(240,-40), init forces inf
QRSD	110	. CONSIDER ANTEROLATERAL INFARCT	Q >30mS, I aVL V3-V6,I,aVL
QT	385		
QTcB	445		
QTcF	424		
--AXIS--			
P	65		
QRS	-54		
T	103		

- ABNORMAL ECG -

12 Lead; Standard Placement

Unconfirmed Diagnosis



Device: Speed: 25 mm/sec Limb: 10 mm/mV Chest: 10.0 mm/mV F 60~ 0.15-150 Hz 100B CL P?